ORIGINAL ARTICLE

Characteristics of canine oral tumors: Insights into prevalence, types, and lesion distribution

Chakkarin Satthathum¹ (D), Supreeya Srisampane² (D), Pollawat Jariyarangsrirattana¹ (D), Pitak Anusorn¹ (D), Panpicha Sattasathuchana³ (D), Naris Thengchaisri³ (D)

¹Faculty of Veterinary Medicine, Surgery Unit, Kasetsart University Veterinary Teaching Hospital, Kasetsart University, Bangkok, Thailand ²Faculty of Veterinary Medicine, Veterinary Diagnostic Center, Kasetsart University, Bangkok, Thailand

³Department of Companion Animal Clinical Sciences, Faculty of Veterinary Medicine, Kasetsart University, Bangkok, Thailand

ABSTRACT

Objective: The escalating prevalence of canine oral tumors has emerged as a considerable health concern. This study examined the prevalence, types, and distributions of lesions linked to canine oral tumors.

Material and Methods: The medical records of 526 dogs diagnosed with oral tumors were analyzed to determine the prevalence, types, and distributions. Tumor stages were classified into four categories using the tumor node metastasis system.

Results: Among the 526 dogs, there were 118 cases of benign tumors and 408 cases of malignant tumors. Acanthomatous ameloblastoma was the most common benign tumor (43.22%), while melanoma was the most common malignant tumor (51.23%). The gingiva was the most common site for both benign and malignant lesions, accounting for 89.83% and 63.73% of cases, respectively. Melanoma, squamous cell carcinoma, and fibrosarcoma were primarily located in the gingiva, whereas osteosarcoma was commonly found in the mandible. Most tumors were classified as stage III (ranging from 46.84% to 74.58%). Of the reported cases, 56.08% were males and 43.92% were females, and the most common breed was mixed at 30.41%, followed by Poodle at 14.25% and Shih Tzu at 11.40%. Moreover, patients with malignant oral tumors (11.6 ± 3.1 years) were significantly older than those with benign tumors (8.9 ± 3.4 years, p < 0.0001).

Conclusion: Gingiva was the primary site for oral tumors, and mainly classified as stage III. These findings emphasize the increasing occurrence of oral tumors in senior and geriatric dogs and provide insights into the prevalent types and distribution.

ARTICLE HISTORY

Received July 11, 2023 Revised July 24, 2023 Accepted July 31, 2023 Published September 30, 2023

KEYWORDS

Acanthomatous ameloblastoma; fibrosarcoma; melanoma; oral tumors; osteosarcoma; squamous cell carcinoma



© The authors. This is an Open Access article distributed under the terms of the Creative Commons Attribution 4.0 License (http://creativecommons.org/ licenses/by/4.0)

Introduction

Canine malignant oral tumors make up approximately 6%–7% of all canine malignant tumors, with the oral cavity identified as the fourth most common location [1–3]. Chronic inflammation, mechanical injury, or drug administration can lead to the development of neoplastic and tumor-like lesions. In both dogs and cats, oral neoplasia is responsible for a small percentage of all cancers. Among dogs, melanoma, squamous cell carcinoma (SCC), and fibrosarcoma are the most prevalent oral malignancies. On the other hand, in cats, SCC and fibrosarcoma are frequently observed [4]. Standard treatment typically involves a wide,

extensive surgical resection to remove the tumor, with the addition of chemotherapy, immunotherapy, and radiation in cases of incomplete tumor removal or high-metastasis tumors [5].

In veterinary medicine, the exact localization and prognosis of most oral lesions are not well documented. Multiple epidemiological investigations have been conducted on oral tumors in dogs and cats [1-3,4,6]. In human medicine, it is estimated that 50% of oral cancers develop from precursor lesions, highlighting the significance of early detection and proper management of pre-malignant lesions in preventive programs [7]. Various cancer types

Correspondence Naris Thengchaisri 🖂 ajnaris@yahoo.com 🗔 Department of Companion Animal Clinical Sciences, Faculty of Veterinary Medicine, Kasetsart University, Bangkok, Thailand.

How to cite this article: Satthathum C, Srisampane S, Jariyarangsrirattana P, Anusorn P, Sattasathuchana P, Thengchaisri N. Characteristics of canine oral tumors: Insights into prevalence, types, and lesion distribution. J Adv Vet Anim Res 2023; 10(3):554–562.

encountered in veterinary clinics demonstrate exceptional similarities to their human counterparts in terms of genetics, molecular characteristics, and clinical presentation [8]. This underscores the immense potential of utilizing companion animals in research to advance our understanding and treatment of cancer in both human and veterinary medicine. Moreover, the histopathologic features of canine oral neoplasia in Thailand have not been described previously. Therefore, investigating the prevalence of canine oral tumors and identifying the risk factors associated with developing certain types of canine oral neoplasia [7] would not only be helpful in guiding veterinarians to perform appropriate diagnostic tests but also in providing information to develop strategies aimed at reducing morbidity and mortality associated with oral neoplasia.

The primary aim of this study was to determine the incidence and distribution of canine oral tumors. Additionally, we conducted an analysis of age, breed, and gender characteristics among dogs afflicted with oral tumors. Furthermore, the investigation explored the anatomical distribution of different oral tumors and their staging based on the TNM classification system.

Materials and Methods

Ethical approval

This study received approval from both the Kasetsart University Institutional Animal Care and Use Committee (approval number #ACKU61-VET-065) and the Ethical Review Board of the Office of the National Research Council of Thailand (NRCT license U1-07457-2561). Written consent was obtained from all dog owners, and the study strictly adhered to the animal care and use standards set by Kasetsart University.

Study period and location

A retrospective review was conducted on cases of canine oral tumors that were presented at the Kasetsart University Veterinary Teaching Hospital, Faculty of Veterinary Medicine, spanning from January 2017 to December 2022.

Study samples

The information was collected from dogs that had been diagnosed with oral neoplasia in the database of the Kasetsart University Veterinary Teaching Hospital Medical Record. Complete medical records and histological slides were evaluated.

Information gathered from the medical records included age, breed, sex, weight, oral cavity lesion, tumor classification, and clinical tumor staging. Histological slides were prepared using formalin-fixed and paraffin-embedded tissues obtained from surgical biopsies. The categorization of all oral lesions was performed according to the adjusted World Health Organization (WHO) classification. Breeds were grouped into categories based on weight, as follows: small breed: \leq 12 kg; medium breed: 12–24 kg; and large breed: >24 kg.

The tumor stages were classified into four categories using the WHO tumor node metastasis (TNM) staging system. Stage I denotes a tumor size of less than 2 cm in diameter, while stage II corresponds to a tumor ranging between 2 and 4 cm in diameter. Stage III indicates a tumor with a diameter exceeding 4 cm, with or without metastasis in the lymph nodes, and stage IV represents a tumor with either lymph node involvement or distant metastasis.

Statistical analysis

The statistical analysis of canine oral tumors was performed using STATA12 (StataCorp, College Station, TX). The data are presented as percentages, and the association between different categorical parameters was evaluated using Fisher's exact test. The distribution of neoplastic lesions in 11 locations of the canine oral cavity was compared between benign and malignant cases using the student's *t*-test. A significance level of p < 0.05 was considered statistically significant.

Results

The total number of reported cases was 526, which included 118 dogs with benign tumors and 408 dogs with malignant tumors (Table 1). Among the reported cases, melanoma was the most prevalent tumor, constituting 39.73% of the total, while SCC followed closely, accounting for 15.02% of the cases (Fig. 1). Acanthomatous ameloblastoma and fibrosarcoma were also found in 9.70% and 11.22% of cases, respectively. The top five tumor types (melanoma, SCC, fibrosarcoma, acanthomatous ameloblastoma, and osteosarcoma) accounted for approximately 81% of all cases. The remaining types of tumors were less common, with each representing less than 5% of cases (Fig. 1). The mean age of the dogs with malignant tumors (11.6 ± 3.1 years) was significantly higher than that of patients with benign tumors (8.9 \pm 3.4 years, *p* < 0.0001). Most cases were small breeds, and there was not a notable variation in the breed distribution among the benign and malignant groups. The mean body weight of the patients with benign tumors (16.2 ± 13.1 kg) was slightly higher than that of patients with malignant tumors (14.1 ± 10.4) kg), but the difference was not statistically significant (p =0.651) (Table 1).

Of the breed types, mixed breed was the most common with 160 cases, of which 63.12% were male and 36.88% were female (Table 2). Poodle was the second most reported breed with 75 cases, of which 42.67% were male and

Cotogony	Culture	Tumo	Tumor type		
Category	Subtype	Benign	Malignant	- p-value	
Number	-	118	408	-	
Age (years)	-	8.9 ± 3.4	11.6 ± 3.1	<0.0001	
Sex, no. (%)	Male	67 (56.78)	228 (55.88)	-	
	Female	51 (43.22)	180 (44.12)	0.916	
Breeds, no. (%)	Small	66 (55.93)	245 (60.05)	-	
	Medium	28 (23.73)	94 (23.04)	-	
	Large	24 (20.34	69 (16.91)	0.613	
Body weight (kg)	-	16.2 ± 13.1	14.1 ± 10.4	0.0651	

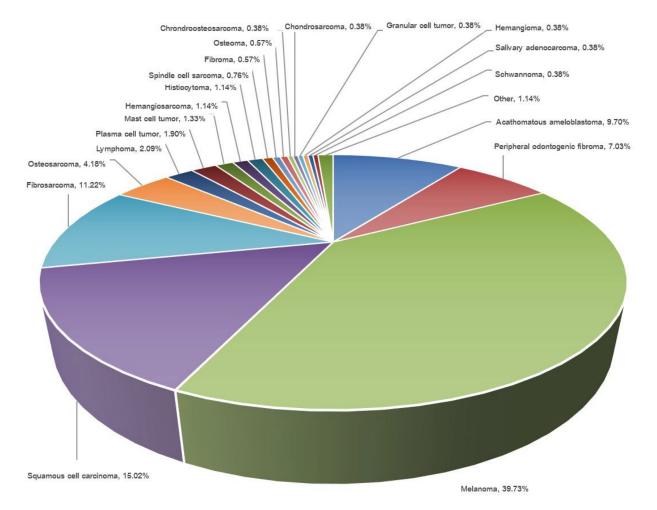

Figure 1. Distribution of canine oral tumors.

57.33% were female. Shih Tzu was the third most reported breed with 60 cases, of which 63.33% were male and 36.67% were female (Table 2). Most breeds had a higher percentage of males affected by oral tumors than females, except for the Poodle, Golden Retriever, Chihuahua, Beagle,

and Yorkshire Terrier. There were a total of 295 male dogs (56.08%) and 231 female dogs (43.92%).

The most common type of benign tumor in canine patients was acanthomatous ameloblastoma, representing 43.22% of all benign tumors. Peripheral odontogenic

Table 2. Breed distribution among dogs with oral tumors.

Breed	Male, no. (%)	Female, no. (%)	Total no. (%)
Mixed	101 (63.12)	59 (36.88)	160 (30.41)
Poodle	32 (42.67)	43 (57.33)	75 (14.25)
Shih Tzu	38 (63.33)	22 (36.67)	60 (11.40)
Golden Retriever	16 (44.44)	20 (55.56)	36 (6.84)
Pomeranian	13 (54.17)	11 (45.83)	24 (4.56)
Chihuahua	8 (42.11)	11 (57.89)	19 (3.61)
Labrador Retriever	11 (64.71)	6 (35.29)	17 (3.23)
Beagle	7 (43.75)	9 (56.25)	16 (3.04)
Bangkaew	8 (66.67)	4 (33.33)	12 (2.28)
Jack Russell Terrier	7 (63.64)	4 (36.36)	11 (2.09)
French Bulldog	7 (70.00)	3 (30.00)	10 (1.90)
Yorkshire Terrier	4 (40.00)	6 (60.00)	10 (1.90)
Others	43 (56.58)	33 (43.42)	76 (14.44)
Total	295 (56.08)	231 (43.92)	526 (100)

fibroma was the second most frequent type, constituting 31.31% of cases. All other types of benign tumors were relatively uncommon, with each type representing less than 5% of cases (Table 3). Of the 408 cases of malignant tumors, melanoma was the most common, representing 51.23%, followed by SCC at 19.36% and fibrosarcoma at 14.46% (Table 4). Other malignant tumor types were relatively rare, each accounting for less than 5% of cases (Table 4).

In both benign and malignant lesions, the gingiva was the predominant site, constituting 89.83% of benign lesions and 63.73% of malignant lesions (Table 5). The tongue was the second-most frequent location for benign lesions, constituting 5.08% of cases. Other sites where benign lesions were observed include the tonsil (0.85%), lip (1.69%), and mandible (2.54%) (Table 5). The lip was the second-most common site for malignant lesions, representing 7.84% of cases. Other sites where malignant lesions were observed include the buccal mucosa (6.62%), hard palate (4.41%), tongue (4.41%), tonsil (3.92%), soft palate (2.94%), mandible (3.68%), and maxilla (1.96%) (Table 5).

Among the 209 cases of melanoma, 69.86% were located in the gingiva, followed by 8.13% on the lips and 7.66% on the buccal mucosa (Table 6). For SCC, 74.68% of the 59 cases were located in the gingiva, and 10.13% were located in the tonsils. No cases of melanoma or SCC were found in the mandible or maxilla (Table 6). The highest percentage of fibrosarcoma cases occurred in the gingiva (66.10%), followed by the hard palate (16.95%), lip (10.17%), and buccal mucosa (6.78%) (Table 6). Most osteosarcoma cases occurred in the mandible (62.50%), followed by the maxilla (25.00%) and the hard palate

(4.17%) (Table 6). Conversely, acanthomatous ameloblastoma was solely identified in the gingiva, accounting for 100% of the 51 cases (Table 6).

Most cases for all tumor types were classified as WHO TNM stage III, ranging from 46.84% for SCC to 74.58% for fibrosarcoma (Fig. 2). The percentage of stage I and stage IV cases for all tumor types was relatively low, ranging from 0% to 8.17% (Fig. 2).

Discussion

The present study revealed a notable age difference between dogs with malignant tumors and those with benign tumors, indicating that dogs with malignant tumors were significantly older. This finding is consistent with previous research that suggested an age-related increase in oral tumor incidence [4–6]. However, there was no noticeable variation in breed distribution between the groups of dogs with benign versus malignant tumors. Contrary to previous research indicating that overweight dogs are more prone to developing specific types of tumors [9,10], no significant distinction in the average body weight of dogs with benign and malignant tumors was observed. However, the difference in body weight between the two groups identified in previous studies was small and may not be clinically significant.

The present retrospective study showed that most oral tumors in dogs were malignant, consistent with the findings of another recent study [4]. The most common types of malignant oral tumors in this study, in decreasing order, were melanoma, SCC, and fibrosarcoma. Canine oral melanoma is recognized as the most prevalent form of

8		,1
Tumor type	No.	% (95% CI)
Acanthomatous ameloblastoma	51	43.22 (34.13–52.66)
Fibroma	3	2.54 (0.53–7.25)
Granulosa cell tumor	2	1.69 (0.21–6.99)
Hemangioma	2	1.69 (0.21–6.99)
Histiocytoma	6	5.08 (1.89–10.74)
Lymphangioma	1	0.85 (0.02–4.63)
Papilloma	1	0.85 (0.02–4.63)
Osteoma	3	2.54 (0.53–7.25)
Peripheral odontogenic fibroma	37	31.31 (23.13–40.54)
Plasma cell tumor	10	8.47 (4.14–15.03)
Schwannoma	2	1.69 (0.21–6.99)
Total	118	100

Table 3. Distribution of benign canine oral tumor types.

CI, confidence interval.

Table 4.	Distribution of malignant canine oral tumor types.

Tumor type	No.	% (95% CI)
Osteosarcoma	22	5.39 (3.41–8.05)
Basal cell carcinoma	1	0.25 (0.01–1.36)
Chondroosteosarcoma	2	0.49 (0.06–1.76)
Chondrosarcoma	2	0.49 (0.06–1.76)
Fibrosarcoma	59	14.46 (11.19–18.25)
Hemangiosarcoma	6	1.47 (0.54–3.17)
Liposarcoma	1	0.25 (0.01–1.36)
Lymphoma	11	2.70 (1.35–4.77)
Mast cell tumor	7	1.72 (0.69–3.50)
Melanoma	209	51.23 (46.26–56.17)
Rhabdomyosarcoma	1	0.25 (0.01–1.36)
Squamous cell carcinoma	79	19.36 (15.64–23.54)
Salivary adenocarcinoma	2	0.49 (0.06–1.76)
Spindle cell sarcoma	4	0.98 (0.27–2.49)
Transmissible venereal tumor	1	0.25 (0.01–1.36)
Undifferentiated carcinoma	1	0.25 (0.01–1.36)
Total	408	100.00

CI, confidence interval.

oral tumor [7,11], with most cases presenting as a brownish-black, firm to friable, and ulcerated mass. However, some cases of amelanotic melanoma may be pinkish [12]. In previous studies, Scottish Terriers, Golden Retrievers, Poodles, Dachshunds, Cocker Spaniels, and Chow Chows have been found to be overrepresented breeds among dogs with oral melanoma [13]. In the present study, the most common oral melanoma was diagnosed in mixed breeds: Poodles, Shih Tzus, and Golden Retrievers. Oral melanoma was most often located in the gingiva, followed by the lip and buccal mucosa, which is consistent with previous research [12]. A male predisposition to oral melanoma was observed in this study, which is also similar to previous findings [14]. The average age of dogs with canine oral melanoma in one presented study was about 12 years [15], while a previously published study reported an average age of 11 years [13]. Canine oral malignant melanoma is an aggressive tumor with a poor prognosis. Early surgical

Site	Benign, no.	% (95% CI)	Malignant, no.	% (95% CI)
Gingiva	106	89.83 (82.91–94.63)	260	63.73 (58.85–68.40)
Lip	2	1.69 (0.21–5.99)	32	7.84 (5.43–10.89)
Tongue	6	5.08 (1.89–10.74)	18	4.41 (2.64–6.88)
Tonsil	1	0.85 (0.02–4.63)	16	3.92 (2.26–6.29)
Mandible	3	2.54 (0.53–7.25)	15	3.68 (2.07–5.99)
Maxilla	-		8	1.96 (0.85–3.83)
Buccal mucosa	-		27	6.62 (4.41–9.48)
Hard palate	-		18	4.41 (2.64–6.88)
Lingual	-		2	0.49 (0.06–1.76)
Soft palate	-		12	2.94 (1.53–5.08)
Total	118	100.00	408	100.00

Table 5. Site of lesions classified as benign or malignant.

CI, confidence interval.

 Table 6.
 Site of lesions of melanoma, SCC, fibrosarcoma, osteosarcoma, and acanthomatous ameloblastoma, no. (%).

Sites	Melanoma	SCC	Fibrosarcoma	Osteosarcoma	Acanthomatous ameloblastoma
Gingiva	146 (69.86)	59 (74.68)	39 (66.10)	2 (8.33)	51 (100)
Lip	17 (8.13)	4 (5.06)	6 (10.17)	-	-
Tongue	5 (2.39)	3 (3.80)	-	-	_
Tonsil	8 (3.83)	8 (10.13)	-	-	_
Mandible	-	-	-	15 (62.50)	-
Maxilla	-	-	-	6 (25.00)	-
Buccal mucosa	16 (7.66)	4 (5.06)	4 (6.78)	-	-
Hard palate	6 (2.87)	1 (1.27)	10 (16.95)	1 (4.17)	-
Soft palate	11 (5.26)	-	-	-	-
Lingual	-	-	-	-	-
Total	209	79	59	24	51

SCC, squamous cell carcinoma.

removal is essential for long-term survival in stage I cases (<2 cm diameter tumor) [16], but advanced cases often experience metastases, treated with radiotherapy and chemotherapy [17].

In this study, SCC emerged as the second most commonly identified oral tumor. Consistent with previous research, SCC has been recognized as a prevalent type of malignant oral tumor in dogs [18,19]. SCC is an epithelial cell tumor that is often a bone-invasive and locally aggressive tumor. The diagnosis of SCC has predominantly been reported in medium- to large-breed dogs [20], which contrasts with the present finding. Moreover, mixed breeds, Shih Tzus, and Poodles were overrepresented in the present study. Oral SCC in dogs is classified as either tonsillar or nontonsillar [1]. The present study revealed that nontonsillar oral SCC was more prevalent, accounting for approximately 90% of the cases. In other studies, nontonsillar oral SCC constituted approximately 50%-78% of cases [21]. Oral SCC has been reported to affect senior and geriatric dogs, with a median age ranging from 8 to 10 years [22,23]. In the present study, the median age of dogs diagnosed with oral SCC was about 11 years, with a higher occurrence in males than females. The general treatment protocol for patients with oral SCC involves either chemoradiation or aggressive surgical removal of the tumor, followed by radiation therapy (RT) with or without chemotherapy [24]. Interestingly, a recent study has indicated that combining RT with immunotherapy may lead to improved response rates in dogs, similar to findings observed in humans [25]. In human research, investigations have been conducted on the use of anti-CTLA-4 immunotherapy for head and neck SCC, either as a monotherapy or

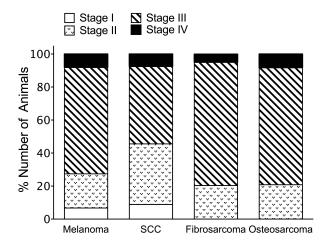

Figure 2. Oral tumor staging in canine malignant oral tumors according to the WHO TNM system. SCC, squamous cell carcinoma.

in combination with other immune-checkpoint inhibitors (anti-programmed cell death protein 1, anti-programmed cell death ligand 1) or radiotherapy [26]. A comprehensive analysis of immunotherapeutic targets in dogs indicates their potential translational significance for forthcoming comparative radio-immunotherapy trials in the future.

Fibrosarcoma was identified as the third-most common oral tumor. It is characterized by malignant mesenchymal cells that are locally invasive and infiltrate adjacent bone. Fibrosarcoma in dogs presents as solid, pink-to-red lumps, commonly affecting the maxillary gingiva and the hard and soft palates in the oral cavity [27]. In this study, the most common location for oral fibrosarcoma was the gingiva, followed by the hard palate, lip, and buccal mucosa, with a median age at diagnosis of approximately 11 years. According to a previous study, oral fibrosarcoma typically develops in medium- to large-breed dogs, notably Golden and Labrador Retrievers, at a median age of 7-9 years, slightly younger than in the present study [5]. Moreover, the present study found that mixed breeds, Poodles, and Shih Tzus were most commonly diagnosed with fibrosarcoma, which is in contrast with a previous report that identified Golden Retrievers as the predominant breed [28].

Osteosarcoma development in humans and canines is influenced by common risk factors, including sex, growth, and puberty [29]. In humans, osteosarcoma often emerges during rapid bone growth in puberty, affecting taller individuals [29]. In canines, osteosarcoma tends to occur in large breeds during the time of late bone closure in canines, primarily affecting weight-bearing bones [30]. In the present study, osteosarcoma cases were found in the mandible, followed by the maxilla and the hard palate. Aggressive management, such as mandibulectomy and maxillectomy combined with neoadjuvant and/or adjuvant RT and chemotherapy, is indicated [31]. Subsequent research revealed that gene expressions in affected dogs that responded and did not respond to chemotherapy treatment showed a resemblance to their human counterparts [29]. This discovery highlights the potential significance of early diagnosis in ensuring successful treatment outcomes for canine oral osteosarcoma.

Canine acanthomatous ameloblastoma was the most frequent type of oral benign tumor in the present study. Previous studies have identified acanthomatous ameloblastoma as the most predominant odontogenic neoplasm in dogs, originating from diverse sources like basal epithelial cells of the oral mucosa, dental lamina, epithelial cell rests of Malassez, or the epithelial lining of an odontogenic cyst [32]. In this study, canine acanthomatous ameloblastoma was predominantly located in the gingiva and presented at a mean age of about 9 years; this finding is in agreement with previous research indicating that this tumor tends to occur in adult dogs [33,34]. Mixed breeds were overrepresented among dogs with canine acanthomatous ameloblastoma.

In the present study, the gingiva was the primary location for both benign and malignant oral tumors, followed by the lip, buccal mucosa, and tongue. The current results align with previous reports [4,6], underscoring the significance of regular oral examinations in dogs for timely tumor detection. Furthermore, the tongue and mandible were the second-most common sites for benign tumors, while the lip, buccal mucosa, and hard palate were the most common sites for malignant tumors. This information could be useful for veterinarians in identifying highrisk areas for tumor development, and veterinarians could target these areas during routine examinations. The present findings revealed that acanthomatous ameloblastoma was exclusively located in the gingiva, while melanoma and SCC were found in various oral sites, suggesting that different types of tumors may have distinct pathogeneses and require different diagnostic and treatment approaches. Moreover, the clinical staging according to the WHO staging system revealed that the most common stage for all malignant tumors in this study was stage III, with tumor diameters larger than 4 cm found frequently. This finding suggests that these tumors may have been diagnosed at a later stage, partly due to insufficient regular oral hygiene care and infrequent oral examinations.

In human medicine, the measurement of cell-free DNA (cfDNA) is extensively employed to monitor tumor characteristics and facilitate cancer treatment surveillance [35]. Notably, targeted sequencing studies have revealed that known driver mutations observed in human melanoma are infrequently encountered in canine melanoma, and investigations focused on cfDNA in canine melanoma remain scarce [36]. A recent study in veterinary medicine indicates that monitoring of long fragments of long interspersed nuclear element-1 from cfDNA and calculation of the DNA integrity index could serve as promising new biomarkers for monitoring the progression of oral malignant melanoma in dogs [16]. This development is a promising non-invasive tool for the diagnosis of oral neoplasms in dogs in the future.

There are several limitations to the present study. First, data were collected from a single participating referral center. This could have resulted in reduced external validity, meaning that the findings may not be generalizable to a broader population. Furthermore, the study's sample size was limited, and there was missing data regarding survival time for patients with malignant tumors. In human medicine, oral cancer development involves various risk factors: tobacco smoking, alcohol consumption, and HPV are extensively studied factors, while inflammation and genetic susceptibility also play a crucial role [7]. Nonetheless, the present study did not investigate additional potential risk factors linked to the emergence of oral tumors, such as diet, environmental influences, and oral hygiene. Prospective studies with larger sample sizes and more comprehensive data collection methods are needed to further investigate the risk factors associated with oral tumors in dogs.

Conclusion

The present study indicates a higher incidence of canine oral malignant tumors compared to canine oral benign tumors, with melanoma and SCC emerging as the predominant malignancies. Notably, the gingiva exhibited the highest frequency of both benign and malignant lesions. Moreover, the study highlights a heightened occurrence of oral tumors in senior and geriatric dogs and mixed-breed canines. These findings emphasize the increasing prevalence of oral tumors in dogs, providing valuable insights into their types and distribution, which can inform the development of more efficacious treatment strategies.

List of abbreviations

cfDNA, cell-free DNA; CTLA-4, cytotoxic T-lymphocyteassociated antigen-4; RT, radiation therapy; SCC, squamous cell carcinoma; TNM, tumour node metastasis; WHO, World Health Organization

Acknowledgments

The animal owners are gratefully acknowledged by the authors for their exceptional cooperation, along with the dental unit staff at Kasetsart University Veterinary Teaching Hospital, Bangkhen campus. The present study was financially supported by the Faculty of Veterinary Medicine, Kasetsart University.

Conflict of interests

The authors declare no conflict of interest.

Authors' contributions

Conceptualization: C.S., S.S., P.J., P.A., P.S., and N.T.; conducting experiments: C.S., S.S., P.J., and P.A.; methodology: C.S., P.S., and N.T.; data analysis: C.S., P.S. and N.T.; writing—original draft preparation: C.S., and N.T; writing—review and editing: C.S., S.S., P.J., P.A., P.S., and N.T.; funding acquisition: C.S. and N.T. All authors read and approved the final version of the manuscript.

References

- [1] Vail DM, Thamm DH, Liptak JM. Cancer of the gastrointestinal tract. Contributions to a Withrow and MacEwen's small animal clinical oncology. 6th edition, W.B. Saunders, St. Louis, MO, pp 432–91, 2020; https://doi.org/10.1016/B978-0-323-59496-7.00023-2
- [2] Shafiuzama M, Sabarish Babu MS, Krishnaveni N, Manoj Prabhakar P, Hemalatha S, Souza NJD. Surgical management of extensive oral tumors by bilateral rostral mandibulectomy in two dogs. Iran J Vet Res 2016; 17(2):137–40.
- [3] Bronden LB, Eriksen T, Kristensen AT. Oral malignant melanomas and other head and neck neoplasms in Danish dogs: data from the Danish Veterinary Cancer Registry. Acta Vet Scand 2019; 51:54– 69; https://doi.org/10.1186/1751-0147-51-54
- [4] Cray M, Selmic LE, Ruple A. Demographics of dogs and cats with oral tumors presenting to teaching hospitals:1996-2017. J Vet Sci 2020; 21(5):e70; https://doi.org/10.4142/jvs.2020.21.e70
- [5] Liptak JM, Withrow SJ. Cancer of the gastrointestinal tract. Contributions to a Withrow and MacEwen's small animal clinical oncology. 6th edition, W.B. Saunders, St. Louis, MO, pp 381–398, 2013; https://doi.org/10.1016/B978-1-4377-2362-5.00022-0
- [6] Mikiewicz M, Paździor-Czapula K, Gesek M, Lemishevskyiand V, Otrocka-Domagala I. Canine and feline oral cavity tumours and tumour-like lesions: a retrospective study of 486 cases (2015-2017). J Comp Pathol 2019; 172:80–7; https://doi.org/10.1016/j. jcpa.2019.09.007
- [7] Irani S. New insights into oral cancer-risk factors and prevention: a review of literature. Int J Prev Med 2020; 11:202; https://doi. org/10.4103/ijpvm.ijpvm_403_18
- [8] Hernández IB, Kromhout JZ, Teske E, Hennink WE, van Nimwegen SA, Oliveira S. Molecular targets for anticancer therapies in companion animals and human: what can we learn from each other? Theranostics 2021; 11(8):3882–97; https://doi.org/10.7150/ thno.55760
- [9] Lund EM, Armstrong J, Kirk CA, Klausner JS. Prevalence and risk factors for obesity in adult dogs from private US veterinary practices. Int J Appl Res Vet Med 2006; 4(2):177–86.
- [10] Weeth LP. Other risks/possible benefits of obesity. Vet Clin North Am Small Anim Pract 2016; 46(5):843–53; https://doi. org/10.1016/j.cvsm.2016.04.007
- [11] Bergman PJ. Canine oral melanoma. *Clin* Tech *Small Anim Pract* 2007; 22(2):55–60; https://doi.org/10.1053/j.ctsap.2007.03.004
- [12] Choi C, Kusewitt DF. Comparison of tyrosinase-related protein-2, S-100, and Melan A immunoreactivity in canine amelanotic melanomas. Vet Pathol 2003; 40(6):713–8; https://doi.org/10.1354/ vp.40-6-713
- [13] Ramos-Vara JA, Beissenherz ME, Miller MA, Johnson GC, Pace LW, Fard A, et al. Retrospective study of 338 canine oral melanomas with clinical, histologic, and immunohistochemical review of 129

cases. Vet Pathol 2000; 37(6):597–608; https://doi.org/10.1354/ vp.37-6-597

- [14] Kudnig ST, Ehrhart N. Survival analysis of oral melanoma in dogs. Vet Cancer Soc Proc 2003; 23:39–45.
- [15] Camerino M, Giacobino D, Manassero L, Lussich S, Riccardo F, Cavallo F, et al. Prognostic impact of bone invasion in canine oral malignant melanoma treated by surgery and anti-CSPG4 vaccination: a retrospective study on 68 cases (2010–2020). Vet Comp Oncol 2021; 20(1):189–97; https://doi.org/10.1111/vco.12761
- [16] Tagawa M, Aoki M. Clinical utility of liquid biopsy in canine oral malignant melanoma using cell-free DNA. Front Vet Sci 2023; 10:1182093; https://doi.org/10.3389/fvets.2023.1182093
- [17] Pazzi P, Steenkamp G, Rixon AJ. Treatment of canine oral melanomas: a critical review of the literature. Vet Sci 2022; 9(5):196; https://doi.org/10.3390/vetsci9050196
- [18] Sharma S, Boston SE, Skinner OT, Perry JA, Verstraete FJM, Lee DB, et al. Survival time of juvenile dogs with oral squamous cell carcinoma treated with surgery alone: a veterinary society of surgical oncology retrospective study. Vet Surg 2021; 50(4):740–7; https://doi.org/10.1111/vsu.13625
- [19] Guscetti F, Nassiri S, Beebe E, Brandao IR, Graf R, Markkanen E. Molecular homology between canine spontaneous oral squamous cell carcinomas and human head-and-neck squamous cell carcinomas reveals disease driver and therapeutic vulnerabilities. Neoplasia 2020; 22(12):778–88; https://doi.org/10.1016/j. neo.2020.10.003
- [20] Nemec A, Murphy B, Kass PH, Verstraete FJM. Histological subtypes of oral non-tonsillar squamous cell carcinoma in dogs. J *Comp Pathol* 2012; 147(2–3):111–20; https://doi.org/10.1016/j. jcpa.2011.11.198
- [21] White RAS. Tumours of the oropharynx. Contributions to BSAVA Manual of Canine and Feline Oncology. 3rd edition, British Small Animal Veterinary Association, Quedgeley, UK, pp. 206–13, 2011.
- [22] Webb JL, Burns RE, Brown HM, LeRoy BE, Kosarek CE. Squamous cell carcinoma. Compend Contin Educ Vet 2009; 31(3):E9.
- [23] Kuhnel S, Kessler M. Prognosis of canine oral (gingival) squamous cell carcinoma after surgical therapy. A retrospective analysis in 40 patients. Tierarztl Prax Ausg K Kleintiere Heimtiere 2014; 42(6):359–66; https://doi.org/10.15654/tpk-140069
- [24] Boss MK, Harrison LG, Gold A, Karam SD, Regan DP. Canine oral squamous cell carcinoma as a spontaneous, translational model for radiation and immunology research. Front Oncol 2023; 12:1033704; https://doi.org/10.3389/fonc.2022.1033704
- [25] Kang J, Demaria S, Formenti S. Current clinical trials testing the combination of immunotherapy with radiotherapy. J Immunother Cancer 2016; 4:51; https://doi.org/10.1186/s40425-016-0156-7

- [26] Leeman JE, Li JG, Pei X, Venigalla P, Zumsteg ZS, Katsoulakis E, et al. Patterns of treatment failure and postrecurrence outcome among patients with locally advanced head and neck squamous cell carcinoma after chemoradiotherapy using modern radiation techniques. JAMA Oncol 2017; 3(11):1487–94; https://doi. org/10.1001/jamaoncol.2017.0973
- [27] Martano M, Iussich S, Morello E, Buracco P. Canine oral fibrosarcoma: changes in prognosis over the last 30 years? Vet J 2018; 241:1–7; https://doi.org/10.1016/j.tvjl.2018.09.005
- [28] Gardner H, Fidel J, Haldorson G, Dernell W, Wheeler B. Canine oral fibrosarcomas: a retrospective analysis of 65 cases (1998-2010). Vet Comp Oncol 2015; 13(1):40–7; https://doi.org/10.1111/ vco.12017
- [29] Simpson S, Rizvanov AA, Jeyapalan JN, de Brot S, Rutland CS. Canine Osteosarcoma in comparative oncology: molecular mechanisms through to treatment discovery. Front Vet Sci 2022; 9:965391; https://doi.org/10.3389/fvets.2022.965391
- [30] Egenvall A, Nødtvedt A, von Euler H. Bone tumors in a population of 400000 insured Swedish dogs up to10 y of age: incidence and survival. Can J Vet Res 2007; 71(4):292–9.
- [31] Mirabello L, Pfeiffer R, Murphy G, Daw NC, Patiño-Garcia A, Troisi RJ, et al. Height at diagnosis and birth-weight as risk factors for osteosarcoma. Cancer Causes Control 2011; 22(6):899–908; https://doi.org/10.1007/s10552-011-9763-2
- [32] Goldschmidt S, Bell C, Waller K, Hetzel S, Soukup JW. Biological behavior of canine acanthomatous ameloblastoma assessed with computed tomography and histopathology: a comparative study. J Vet Dent 2020; 37(3):126–32; https://doi. org/10.1177/0898756420969869
- [33] Fiani N, Verstraete FJM, Kass P, Cox DP. Clinicopathologic characterization of odontogenic tumors and focal fibrous hyperplasia in dogs: 152 cases (1995-2005). J Am Vet Med Assoc 2011; 238(4):495–500; https://doi.org/10.2460/javma.238.4.495
- [34] Goldschmidt SL, Bell CM, Hetzel S, Soukup J. Clinical characterization of canine acanthomatous ameloblastoma (CAA) in 263 dogs and the influence of postsurgical histopathological margin on local recurrence. J Vet Dent 2017; 34(4):241–7; https://doi. org/10.1177/0898756417734312
- [35] Manoharan A, Sambandam R, Bhat V. Recent technologies enhancing the clinical utility of circulating tumor DNA. Clin Chim Acta 2020; 510:498–506; https://doi.org/10.1016/j.cca.2020.08.010
- [36] Hendricks WPD, Zismann V, Sivaprakasam K, Legendre C, Poorman K, Tembe W, et al. Somatic inactivating PTPRJ mutations and dysregulated pathways identified in canine malignant melanoma by integrated comparative genomic analysis. PLoS Genet 2018; 14(9):e1007589; https://doi.org/10.1371/journal.pgen.1007589